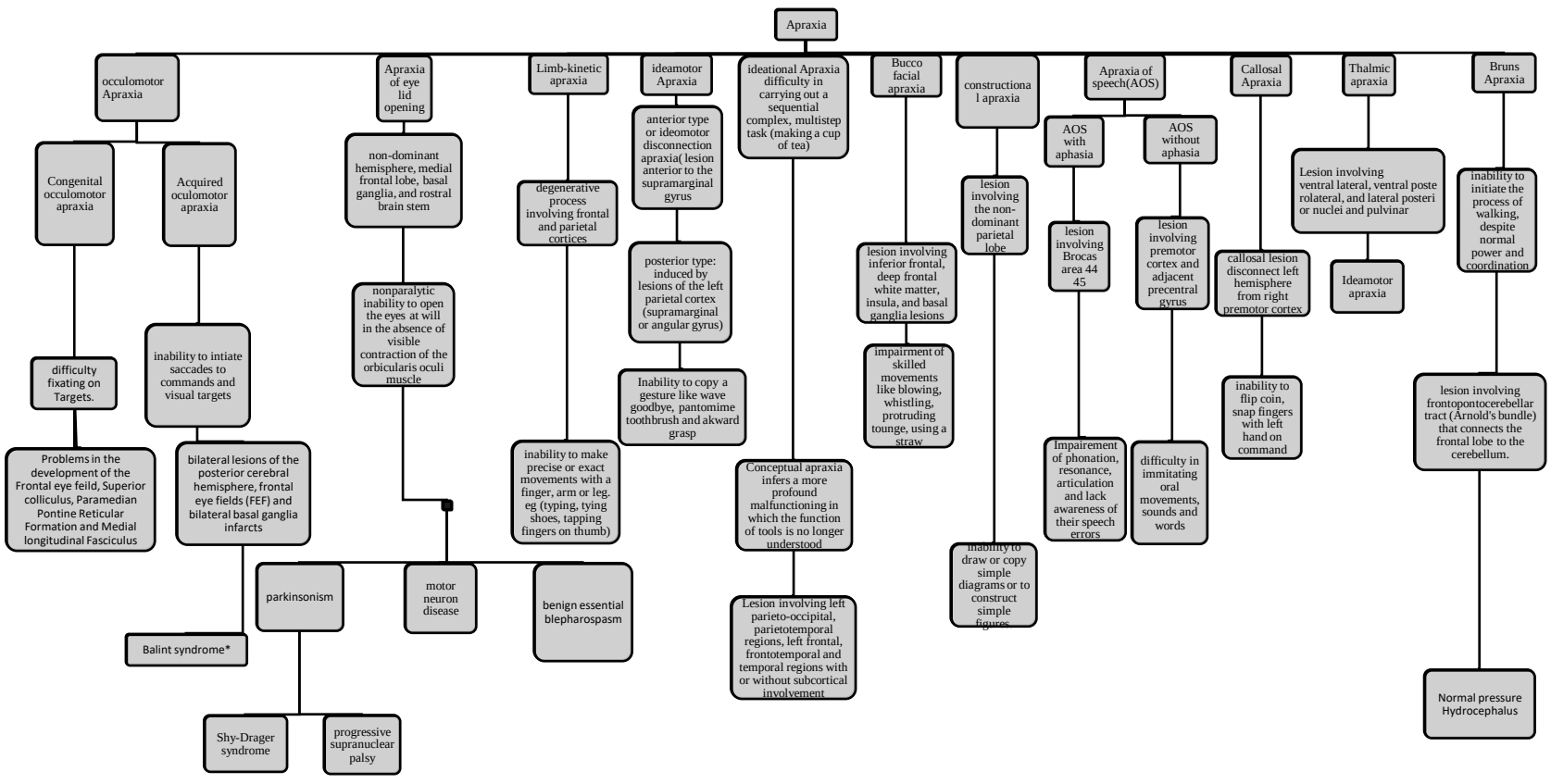

*Balint syndrome comprises of optic ataxia**, oculomotor apraxia**, and simultagnosia**,** seen with bilateral parietal lobe lesions.

Jim Thomas, K.V.G.M.C, medical graduate